

Ashok Moori

From: Ashok Reddy <ashokvar@gmail.com>
Sent: Thursday, February 12, 2026 2:47 PM
To: Ashok Moori
Subject: endoscopy అమ్మ

***** EXTERNAL EMAIL *****

NAME

:: Mrs. Rama Thulasamma

Patient ID

REFERRED BY ::

Age

UPPER GI ENDOS

Instrument

:: EG 720-R GASTROSCOPE

Indication

:: Anaemia for evaluation

Sedation

:: Nil

Pharynx

:: Normal

Esophagus

:: Small varices noted. Erosions noted.

GE Junction

:: is at 38 cm.

Stomach

Fundus

:: Mosaic pattern of mucosa noted.

Body

:: Mosaic pattern of mucosa noted.

Antrum

:: A clean based ulcer & scars of healed

Duodenum

D1

:: Erosions noted.

D2

:: Normal

Name: M. Rama Thulasamma

CADx

DM: (+)

HTN: (+)

Thyroid: x

Alcohol:

Smoking:

HbS Ag | Negative

Hcv

19/9/25

OT/PT - 37/25

HbA1c - 6.7%

on

→ Fibrogastromoscopy on
28/2/26

Adv.

UGI Endoscopy

Small esophageal
~~stomach~~ varic
gastric ulcer

Gastric
pH 4 (+)

X 15

మాత్రమే చెల్లుతుంది.

A/A #1/81, హివ
15 days

D2

:: Normal

Endoscopic Opinion ::

SMALL ES
LA GRADI
PORTAL F
GASTRIC
BULBAR I



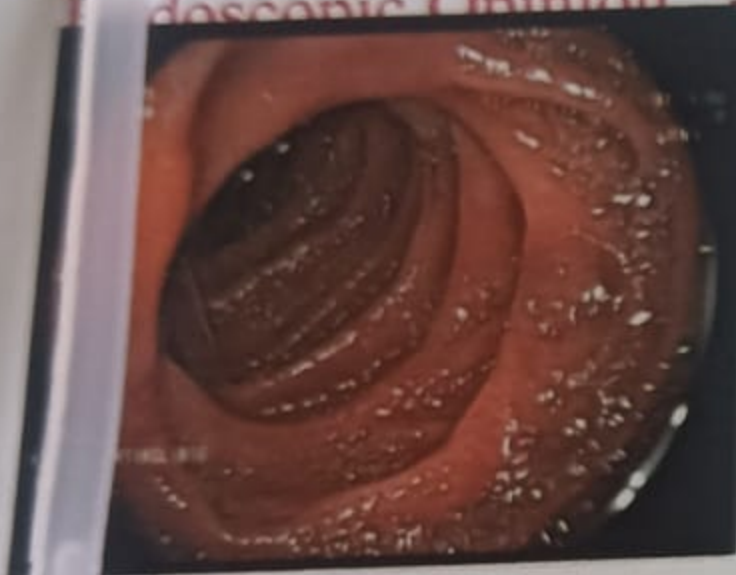

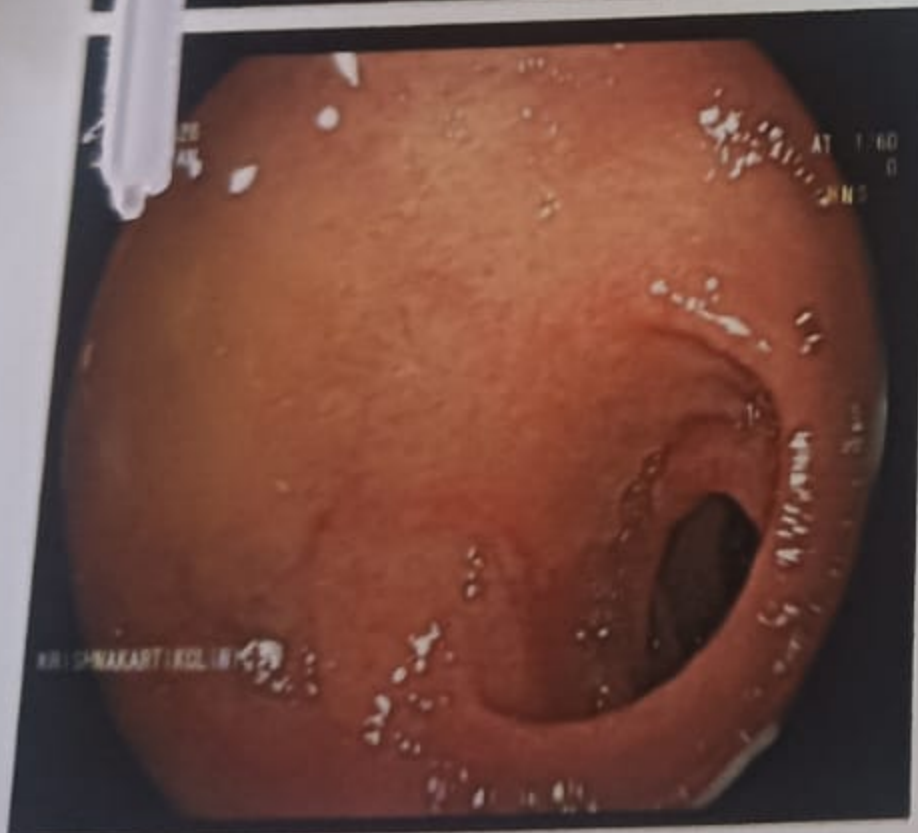

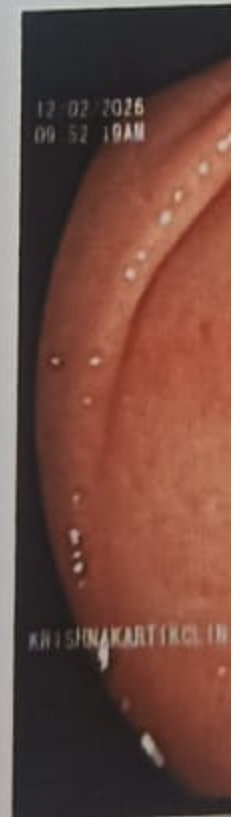

CANX

ACTH C. 600 (1000 U) 1000 U

adrenal / regulation
adrenal
inhib
01/01 - 20/01
adrenal - 0.75

adrenal in
2.0/2.0

adrenal
0.91 Endocrine
small esophageal
adrenal vein
Gastric ulcer
pH 9.4

→ T. VOM 2
1-
→ T. CARVE
3.12.50

→ T. SENSE
1-0-0
X 15 days ကာလအတွက်



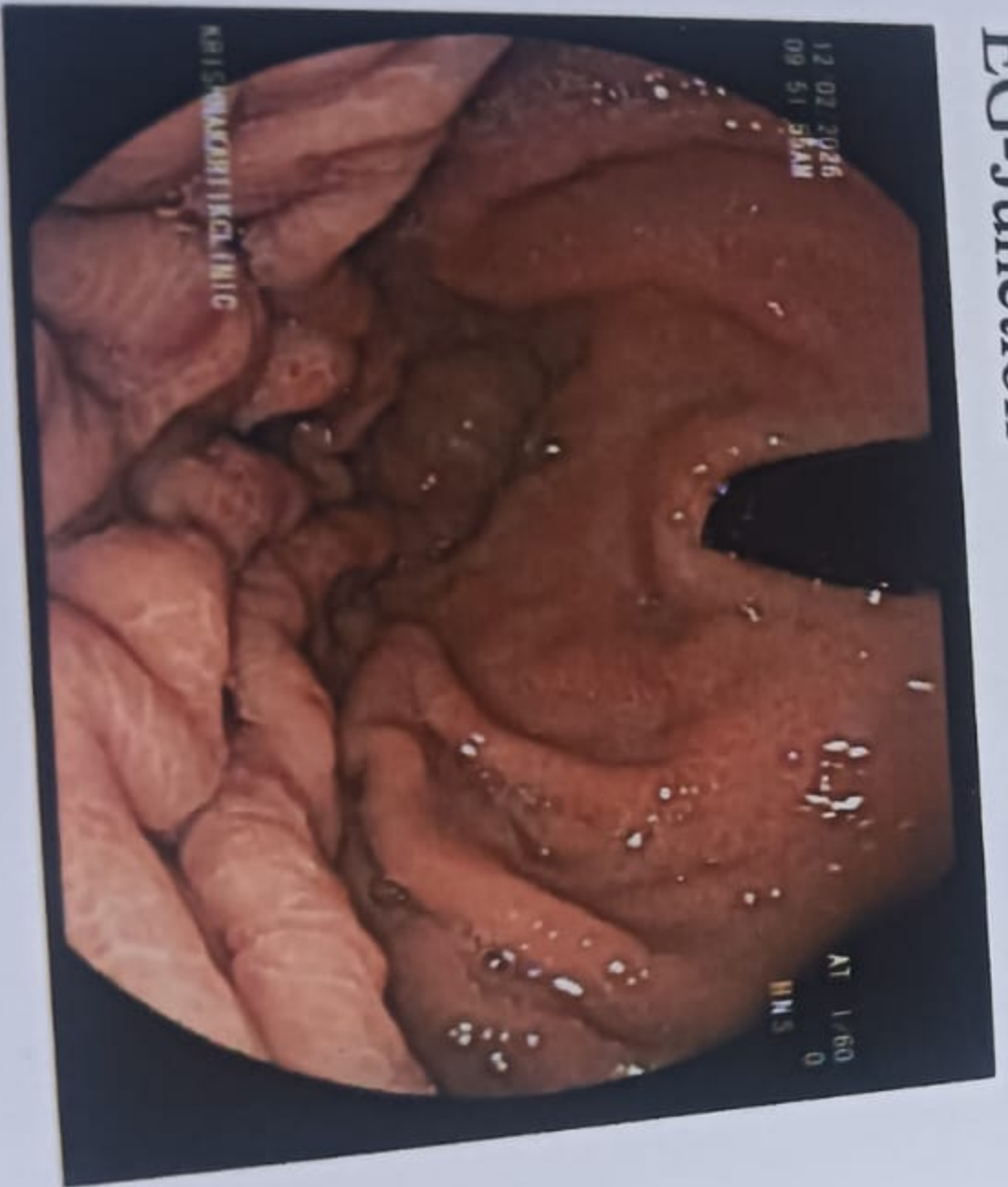

Fundus



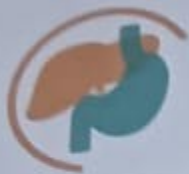

KRISHNA KARTIK GASTRO AND LIVER CLINIC
1/81, Beside Himalaya Hospital, Yerramukkapalli, Kadapa - 516004
Phone No : 9494650950

NAME :: Mrs. Rama Thulasamma

Patient ID :: 260212003

DATE :: 12-0

Age :: 75 Y

Sex :: F

REFERRED BY ::

UPPER GI ENDOSCOPY

Instrument :: EG 720-R GASTROSCOPE
Indication :: Anaemia for evaluation
Sedation :: Nil
Pharynx :: Normal
Esophagus :: Small varices noted. Erosions noted.
GE Junction :: is at 38 cm.

Stomach

Fundus :: Mosaic pattern of mucosa noted.
Body :: Mosaic pattern of mucosa noted.
Antrum :: A clean based ulcer & scars of healed ulcers noted.

Duodenum

D1 :: Erosions noted.

D2 :: Normal

Endoscopic Opinion :: **SMALL ESOPHAGEAL VARICES.**
LA GRADE "A" EROSIVE ESOPHAGITIS.



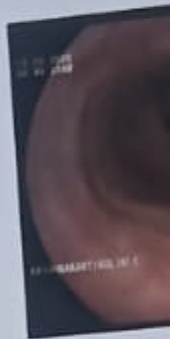

Esophagus



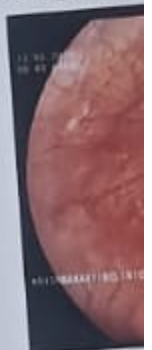

EG-Jun



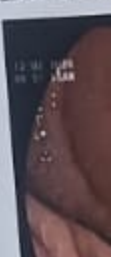

Sent from my iPhone